

clinFHIR

Clinical Scenario

5 year old boy

- **First consultation**

- Complaining of pain in the right ear for 3 days with an elevated temperature. On examination, temperature 38.5 degrees and an inflamed right ear drum with no perforation. Diagnosis Otitis Media, and prescribed Amoxil 250mg TDS for 5 days

- **Follow up consultation**

- 5 days later returned with an itchy skin rash. No breathing difficulties. On examination, urticarial rash on both arms. No evidence meningitis. Diagnosis of penicillin allergy. Antibiotics changes to erythromycin and advised not to take penicillin in the future.

Patient

Encounter

Condition

Observation

Med

Allergy

Looking at the relationships



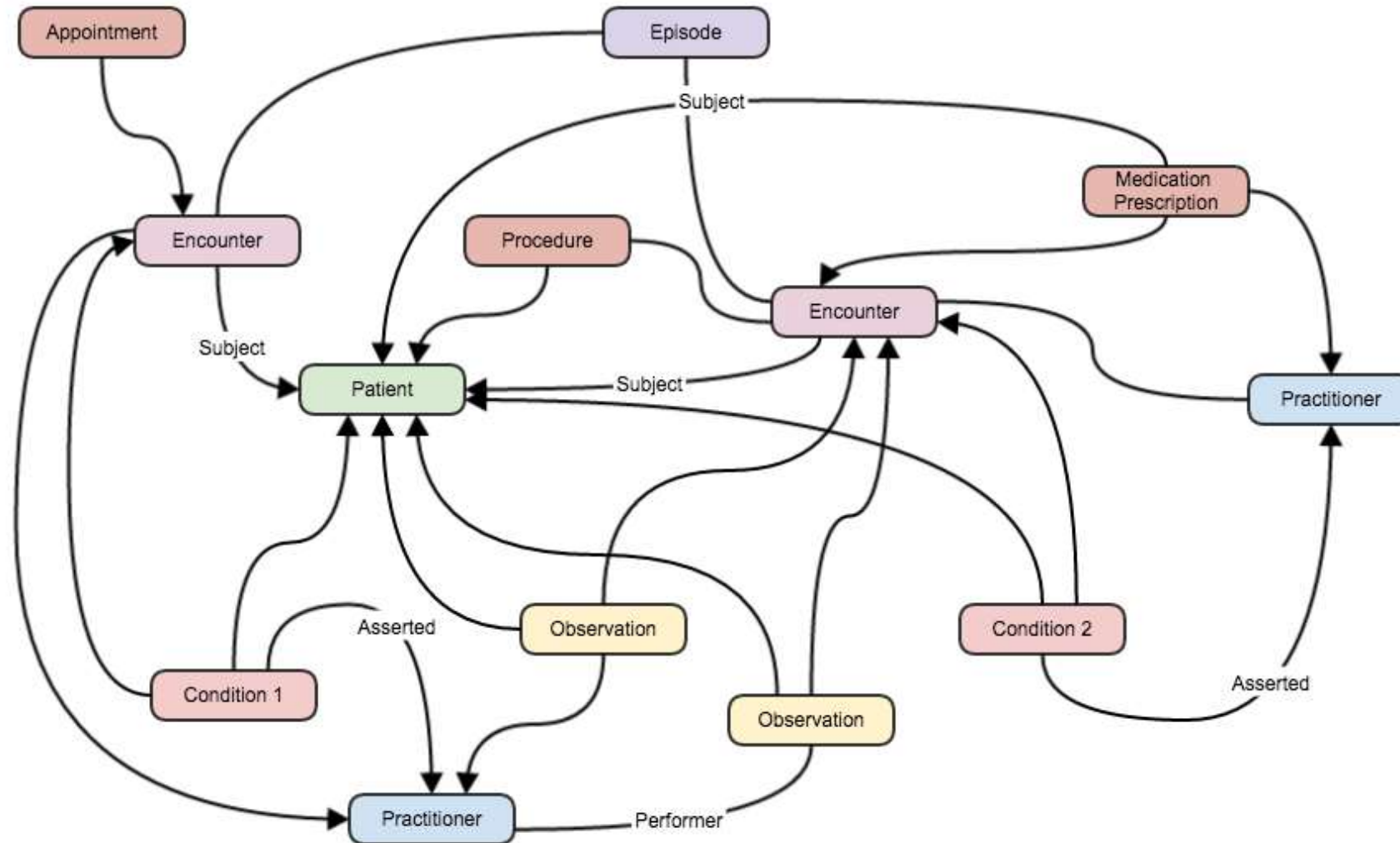

Visualizing FHIR

- clinFHIR
 - Educational tool
 - For non-techies (especially clinicians & BA)
- Resource Builder
 - View Resources
 - Link Resources
 - Create FHIR documents
 - Create Condition
 - Library

Exercise ClinFHIR.com

- Open ClinFHIR.com
- Watch ScenarioBuilder Video Introduction (its a bit old)
- Build the scenario from the video

Exercise

- Scenario Arztvisite